



~~FIG. 13~~

Flexor
Digitorum

96 →

3rd Plantar
interosseus
FL. Digitorum
Longus

Abductor
Digiti V
(brevis
minimi)



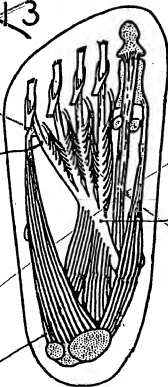

~~FIG. 14~~



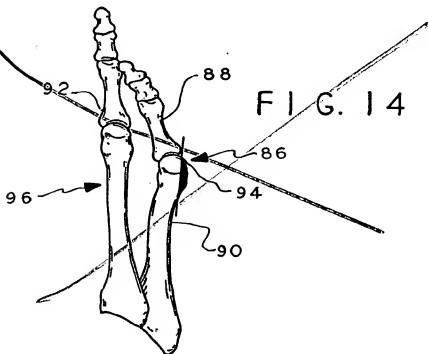

~~FIG. 15~~



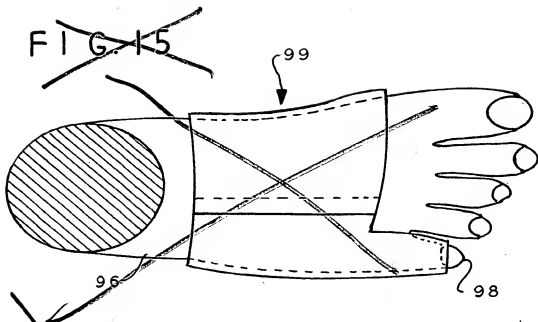

~~FIG. 16~~



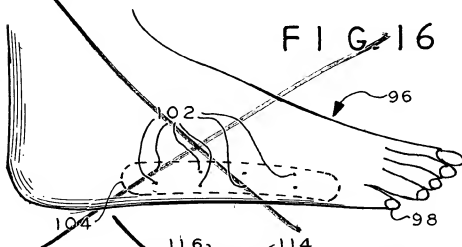

~~FIG. 17~~

